

CORRECTION

Open Access



Correction to: Sudden onset of syncope and disseminated intravascular coagulation at 14 weeks of pregnancy: a case report

Mayumi Kamata¹, Tetsuo Maruyama^{2*}, Tomizo Nishiguchi³ and Shinya Iwasaki¹

Correction to: *BMC Pregnancy and Childbirth* 20, 406 (2020)
<https://doi.org/10.1186/s12884-020-03083-8>

Following publication of the original article [1], the authors identified an error in Fig. 2 legend. The legend of Fig. 2a and Fig. 2b was reversed.

The figure and corrected legend has been included in this correction and the original article has been corrected.

Author details

¹Department of Obstetrics and Gynecology, Shizuoka City Shimizu Hospital, 1231 Miyakami, Shimizu-ku, Shizuoka-shi, Shizuoka 424-8636, Japan.

²Department of Obstetrics and Gynecology, Keio University School of Medicine, 35 Shinanomachi, Shinju-ku, Tokyo 160-8582, Japan. ³Department of Obstetrics, Perinatal Medical Center, Shizuoka Children's Hospital, 860, Urushiyama, Aoi-ku, Shizuoka-shi, Shizuoka 420-8660, Japan.

Published online: 28 July 2020

Reference

1. Kamata, et al. *BMC Pregnancy and Childbirth*. 2020;20:406. <https://doi.org/10.1186/s12884-020-03083-8>.

The original article can be found online at <https://doi.org/10.1186/s12884-020-03083-8>.

* Correspondence: tetsuo@keio.jp

²Department of Obstetrics and Gynecology, Keio University School of Medicine, 35 Shinanomachi, Shinju-ku, Tokyo 160-8582, Japan



© The Author(s). 2020 **Open Access** This article is licensed under a Creative Commons Attribution 4.0 International License, which permits use, sharing, adaptation, distribution and reproduction in any medium or format, as long as you give appropriate credit to the original author(s) and the source, provide a link to the Creative Commons licence, and indicate if changes were made. The images or other third party material in this article are included in the article's Creative Commons licence, unless indicated otherwise in a credit line to the material. If material is not included in the article's Creative Commons licence and your intended use is not permitted by statutory regulation or exceeds the permitted use, you will need to obtain permission directly from the copyright holder. To view a copy of this licence, visit <http://creativecommons.org/licenses/by/4.0/>. The Creative Commons Public Domain Dedication waiver (<http://creativecommons.org/publicdomain/zero/1.0/>) applies to the data made available in this article, unless otherwise stated in a credit line to the data.

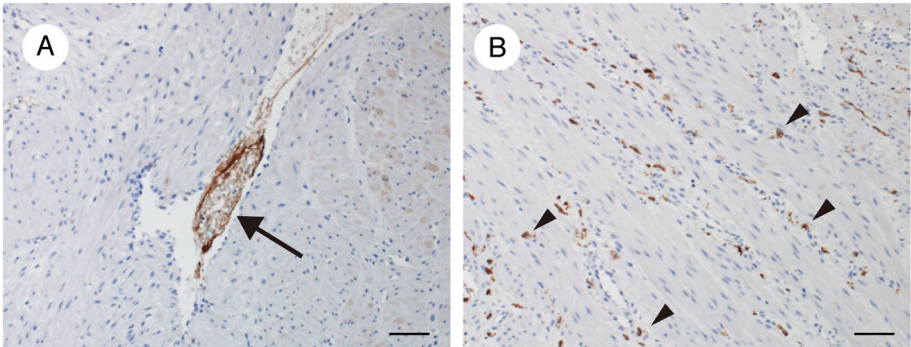

Fig. 2 Immunohistochemical staining of the myometrium (hysterectomy specimen). **a** Zinc coproporphyrin-1-positive material (arrow) in a uterine vessel. **b** Complement component 5a receptor-positive cells (arrowheads) are present in the myometrium