CASE REPORT

Fetal goiter identified in a pregnant woman with triiodothyronine-predominant graves' disease: a case report

(2020) 20:344

Akiko Fujishima^{1*}, Akira Sato^{1,2}, Hiroshi Miura¹, Yuki Shimoda¹, Saeko Kameyama¹, Chika Ariake¹, Hiroyuki Adachi³, Yuki Fukuoka⁴ and Yukihiro Terada¹

Abstract

Background: Approximately 10% of all Graves' disease cases are triiodothyronine (T3)-predominant. T3predominance is characterized by higher T3 levels than thyroxine (T4) levels. Thyroid stimulating hormone receptor autoantibody (TRAb) levels are higher in T3-predominant Graves' disease cases than in non-T3-predominant Graves' disease cases. Treatment with oral drugs is difficult. Here, we report a case of fetal goiter in a pregnant woman with T3-predominant Graves' disease.

Case presentation: A 31-year-old woman had unstable thyroid function during the third trimester of pregnancy, making it impossible to reduce her dosage of antithyroid medication. She was admitted to our hospital at 34 weeks of gestation owing to hydramnios and signs of threatened premature labor, and fetal goiter (thyromegaly) was detected. The dose of her antithyroid medication was reduced, based on the assumption that it had migrated to the fetus. Subsequently, the fetal goiter decreased in size, and the hydramnios improved. The patient underwent elective cesarean delivery at 36 weeks and 5 days of gestation. The infant presented with temporary symptoms of hyperthyroidism that improved over time.

Conclusions: The recommended perinatal management of Graves' disease is to adjust free T4 within a range from the upper limit of normal to a slightly elevated level in order to maintain the thyroid function of the fetus. However, in T3-predominant cases, free T4 levels may drop during the long-term course of the pregnancy owing to attempts to control the mother's symptoms of thyrotoxicosis. Little is known about the perinatal management and appropriate therapeutic strategy for T3-predominant cases and fetal goiter. Therefore, further investigation is necessary.

Keywords: Triiodothyronine-predominant graves' disease, Fetal goiter, Perinatal management, Antithyroid drug, Block-replace therapy, Case report

data made available in this article, unless otherwise stated in a credit line to the data.

Background

Fetal goiter is a diffuse enlargement of the fetal thyroid gland that can occur regardless of the status of the thyroid's function. However, it has been reported that a fetal goiter is often associated with a change in thyroid

* Correspondence: fujishimaa@med.akita-u.ac.jp

BMC

This dysfunction can carry over into the neonatal period. Antithyroid drugs administered during pregnancy have a stronger suppressive effect on the fetus' thyroid function © The Author(s), 2020 Open Access This article is licensed under a Creative Commons Attribution 4.0 International License. which permits use, sharing, adaptation, distribution and reproduction in any medium or format, as long as you give appropriate credit to the original author(s) and the source, provide a link to the Creative Commons licence, and indicate if changes were made. The images or other third party material in this article are included in the article's Creative Commons licence, unless indicated otherwise in a credit line to the material. If material is not included in the article's Creative Commons licence and your intended use is not permitted by statutory regulation or exceeds the permitted use, you will need to obtain

permission directly from the copyright holder. To view a copy of this licence, visit http://creativecommons.org/licenses/by/4.0/. The Creative Commons Public Domain Dedication waiver (http://creativecommons.org/publicdomain/zero/1.0/) applies to the

function [1]. Fetal goiter is an extremely rare condition

that affects one out of 30,000–50,000 pregnancies [2]. In

pregnant women with Graves' disease, the antithyroid

drug or thyroid stimulating hormone (TSH) receptor

autoantibody (TRAb) migrates across the placenta, increasing the fetus' risk of goiter and thyroid dysfunction.



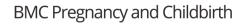

Open Access

¹Department of Obstetrics and Gynecology, Akita University Hospital, 1-1-1 Hondo, Akita 010-8543, Japan

Full list of author information is available at the end of the article

than on the mother's thyroid function. As a result, both the Graves' Disease Guidelines (Japan Thyroid Association) [3] and the Guidelines of the American Thyroid Association [4] recommend that the mother's free thyroxine (FT4) levels be adjusted to a range within the upper limit of normal to slightly elevated compared to those in a non-pregnant woman. However, in the case of triiodothyronine (T3)-predominant Graves' disease, which accounts for approximately 10% of all Graves' disease cases, if the FT4 levels are controlled as described above, then the free triiodothyronine (FT3) levels become elevated, thus preventing suppression of the mother's hyperthyroidism symptoms. It is difficult to achieve remission with oral medication in women with T3-predominant Graves' disease; the recommended treatment is either isotope therapy or surgery [5].

In suspected cases of fetal thyroid dysfunction, the antithyroid drug dose administered to the mother is increased when the results of percutaneous umbilical blood sampling (PUBS) and/or fetal ultrasound indicate fetal hyperthyroidism. However, for fetal hypothyroidism, it is useful to decrease the mother's antithyroid dose, and administer levothyroxine in the amniotic fluid [6, 7].

Here, we report the case of a pregnant woman with T3-predominant Graves' disease that was challenging to manage and resulted in fetal goiter.

Case presentation

A 31-year-old woman (G1, P0) had been diagnosed with Graves' disease at 16 years of age. She discontinued treatment at her own discretion but was advised to resume treatment when she expressed her desire to become pregnant. At the time treatment had resumed, her TRAb (second generation) level was 211 IU/L (normal range: < 1.75 IU/L). Her family history was negative.

History of current disease

The patient became pregnant naturally, at a time when her thyroid function was not satisfactorily controlled by a high dose of propylthiouracil (PTU). An alternative treatment (isotope therapy or surgery) was being considered. Because of hyperemesis gravidarum, oral medications were no longer an option, resulting in her thyroid function deteriorating during week 13 of her pregnancy. Her TRAb level was 43.6 IU/L at that time, and a daily dose of 50 mg potassium iodide (KI) was administered. As a result, her thyroid function was under control, and KI administration was discontinued at week 17. The patient's FT3 level fluctuated between normal and elevated, whereas her FT4 and TSH levels were low. Her TRAb level gradually declined but was still high at week 33 (18.4 IU/L).

At 33 weeks and 5 days of gestation, the amniotic pocket and the cervical lengths were 8.1 and 2.6 cm, respectively, indicating worsening hydramnios and threatened premature labor. A blood test showed that the patient's TSH level had increased to within the normal range. Because prepregnancy reduction in her antithyroid medication caused sudden worsening of her thyroid function, she was prescribed a daily supplementary course of 25 μ g levothyroxine. At 34 weeks of gestation, she was admitted for hydramnios management and prevention of threatened premature labor.

Progress of post-admission therapy

On admission, blood sampling showed an increased TSH level; thus, her thyroid function had improved. Because she was experiencing frequent uterine contractions, we consulted the Department of Diabetes and Endocrinology at our hospital and initiated a continuous drip of ritodrine hydrochloride under careful monitoring for aggravation of hyperthyroidism. At 34 weeks and 4 days of gestation, a transabdominal ultrasound indicated enlargement of the fetal thyroid. It showed a transverse diameter and circumference of 58.4 and 178 mm, respectively (mean values at the 35th week of pregnancy: 18.9 mm and 51.1 mm respectively [8]) (Fig. 1a). The blood flow was diffusely increased (Fig. 1b), and hydramnios was observed. In addition, the epiphyseal nucleus of

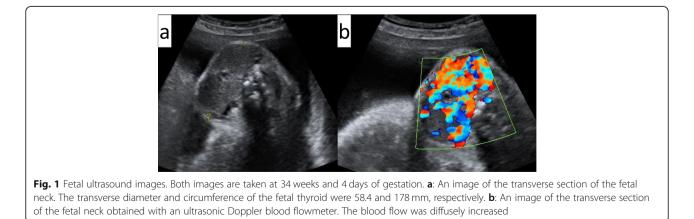

the distal femur could not be confirmed. The fetus was in face presentation (Fig. 2a). We assumed that the cause of the hydramnios was the inability to swallow the amniotic fluid due to the size of the thyroid. We suspected that the PTU had crossed the placenta and migrated to the fetus, causing fetal goiter; therefore, we initiated a reduced dose of antithyroid medication for the mother at 34 weeks and 5 days of gestation. After reducing the PTU dose from 200 to 100 mg/day, neither the mother nor the fetus showed signs of hyperthyroidism. The dose of PTU was gradually reduced to 50 mg/day, while the levothyroxine dose was increased to 100 µg/day. The fetal thyroid showed a shrinking tendency, as magnetic resonance imaging (MRI) performed at 36 weeks and 3 days of gestation showed a 3-cm fetal thyroid transverse diameter (transverse section; Fig. 2b). The next day, an ultrasound indicated that the AFI had decreased from 24 to 15 cm, and that the fetus' thyroid blood flow had returned to normal (restricted to the thyroid margins). The fetus had moved into a normal flexion position.

Because of the goiter, we were unable to confirm that there would be a patent airway after delivery. Therefore, we speculated that a tracheotomy would be necessary. After consultation with both the Department of Neonatal Medicine and the Department of Pediatric Surgery, an elective cesarean delivery was performed at 36 weeks and 5 days of gestation. On day 7 after delivery, the mother showed signs of hyperthyroidism, which necessitated an increase in her PTU dose.

A diagram describing the therapeutic course from prepregnancy to postpartum is shown in Fig. 3.

Neonatal progress

The infant was a male, weighing 2817 g, with Apgar scores of 8 and 9 at 1 and 5 min, respectively. His umbilical aortic blood pH was 7.26. The anterior cervical region had a transverse diameter of 40 mm, indicating an enlarged thyroid gland (Fig. 4). Crying was normal, and no resuscitation was necessary. The infant was admitted to the neonatal intensive care unit (NICU) immediately after birth because of premature delivery and goiter. No bradycardia was observed, and other than the goiter, no external deformities that would suggest congenital hypothyroidism, such as megaloglossia or umbilical hernia, were observed.

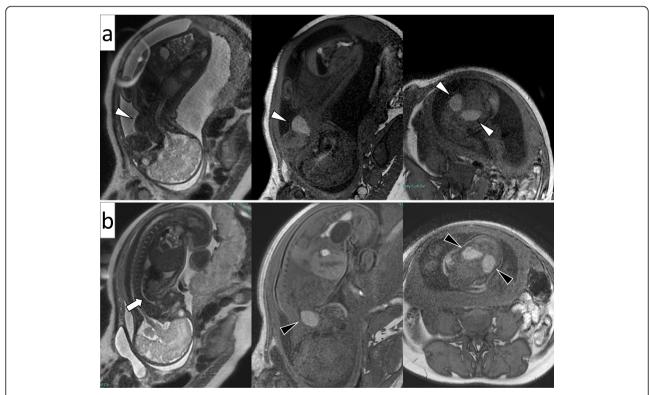

Fig. 2 Fetal MRI images. Left: T2-weighted sagittal section of the fetus, Middle: T1-weighted sagittal section of the fetus, Right: T1-weighted transverse section of the fetus. **a**: Images taken at 34 weeks and 5 days of gestation. The anterior side of the cervical region of the fetus is swollen and protruding, and the fetus is in face presentation. The cervical region of the fetus shows a mass with left-right symmetry. T1-weighted images are hyperechoic and T2-weighted images are hypoechoic (\triangle). **b**: Images taken at 36 weeks and 3 days of gestation. The cervical mass of the fetus (\blacktriangle) shows no change in the MRI intensity, although it does show slight tendency toward shrinkage. The fetus is in a normal, flexed presentation, and the volume of amniotic fluid has decreased. A T2-weighted sagittal section of the fetus confirms the fetal airway (Ω)

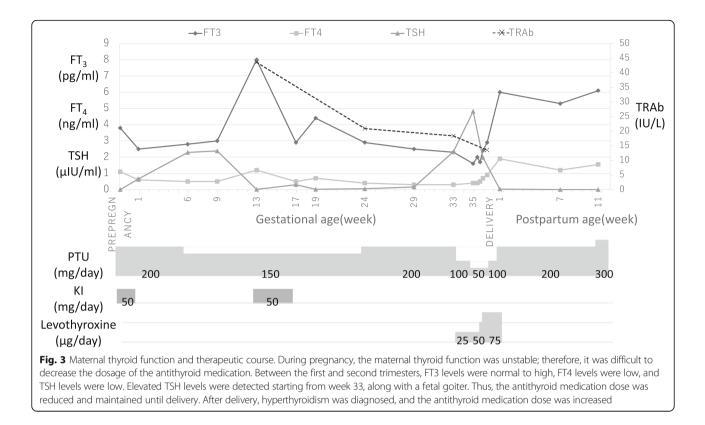

A sonography indicated that the thyroid gland had a left-to-right transverse diameter of 41.4 mm (normal range [mean $\pm 2\text{SD}$]: $13.9 \pm 4.0 \text{ mm}$ [9]) and an isthmus of 5.2 mm, indicating enlargement. An ultrasound showed no increased blood flow. Radiographs indicated no epiphyseal nucleus of the distal femur, which showed that fetal bone maturation was delayed because of the fetal hypothyroidism.

Thyroid function tests were conducted using the umbilical blood at delivery, and the results were as follows: FT3, 1.7 pg/mL (normal range [mean \pm SD]: 1.70 \pm 0.034 pg/ml); FT4, 1.6 ng/dL (normal: $1.17 \pm 0.14 ng/dl$); and TSH, 25.18 μ IU/mL (normal: 10.27 ± 6.31 μ IU/mL) [10]. The TRAb level was 17.4 IU/L. No treatment was given until 5 days of age, when thyroid function tests indicated a tendency toward hyperthyroidism, (FT3 = 3.5 pg/mL,FT4 = 2.7 ng/dL, and TSH = $2.56 \mu IU/mL$). The infant was administered a course of thiamazole (MMI) (0.5 mg/ kg/day). No major changes in the size of the infant's thyroid gland were observed during the hospital stay. Because of neonatal jaundice, the infant was treated with 24-h phototherapy starting at 4 days of age. His progress was stable, and he was discharged at 18 days of age, weighing 3.1 kg. Following discharge, the MMI dose was gradually decreased as TRAb levels dropped, and it was discontinued at 51 days of age. At 10 months of age, the infant's thyroid function was normal, despite persistent goiter. There was no evidence of any developmental delays. Currently, the infant is under the continuous care of the Department of Pediatrics.

Discussion and conclusions

In this study, we report a case of a fetal goiter in a pregnant woman with T3-predominant Graves' disease. Pregnant women with Graves' disease, which can cause fetal goiter, are relatively common. Graves' disease is found in 0.1–0.4% of all pregnant women [11]. In a previous case series summarizing 11 cases involving pregnant women with Graves' disease, two cases (19%) of fetal goiter were reported [12]. Therefore, there is a need to carefully manage such cases.

In the present case, during the 13th week of pregnancy, the patient's TRAb level was 43.6 IU/L, indicating a high risk of fetal Graves' disease. T3-predominant Graves' disease is known to promote the activity of the thyroxine 5'-deiodinase (T45'D) in the thyroid gland [5], resulting in T4-to-T3 conversion within the thyroid gland. Thus, during treatment with antithyroid drugs, the T4 blood level is adjusted within the normal range, but the T3 blood level remains elevated. Remission is unsuccessful through the use of oral medications, resulting in surgery in many cases [5]. Additionally, hyperthyroidism is known to be a risk of premature delivery [13]. In the present case, because of the risk of premature birth, attempts were made to adjust the FT3 levels within the normal range. As a result, the mother's FT4 during pregnancy was maintained at a low level. When

thyroid function cannot be controlled, even with high doses of antithyroid medications, surgery is an alternative treatment. The second trimester is the optimum timing for such surgery however, our patient expressed

Fig. 4 Photographs of the neonate's neck region. The anterior

cervical region has a transverse diameter of 40 mm, indicating

thyroid gland enlargement

timing for such surgery; however, our patient expressed an aversion to surgery during pregnancy. After the 33rd week, we added levothyroxine therapy to compensate for the FT4 levels to prevent fetal hypothyroidism. However, because antithyroid medication migrates to the fetus from the mother more predominantly than T4 [14, 15], the fetus developed fetal goiter.

Either fetal hyperthyroidism or hypothyroidism can be present with a fetal goiter. A sampling of umbilical blood through PUBS is a useful technique for definitive diagnosis; however, it is known that PUBS is associated with an increased risk of fetal mortality [16]. Because the patient was already in the 35th week of pregnancy when the fetal goiter was detected, we chose not to conduct an invasive procedure, but instead opted to perform ultrasound, a minimally invasive method for assessing fetal thyroid function [17]. The ultrasound indicated increased, diffuse blood flow in the thyroid, suggesting hyperthyroidism. Nevertheless, we strongly suspected hypothyroidism on the basis of delayed development of the femur, absence of fetal tachycardia, and normal fetal movement. The use of T1-weighted MRI images in the assessment of fetal thyroid function has been reported [18]. In brief, this report assessed the thyroid-to-muscle signal intensity ratio (SIR) and showed that SIR values were significantly lower in cases of fetal hypothyroidism than in euthyroid cases. In the present case, the results suggested that thyroid function was between normal and low, and the possibility of fetal hyperthyroidism was considered low. Because we suspected fetal hypothyroidism, we reduced the dose of the antithyroid medication, which led to fetal thyroid shrinkage and a decrease in the volume of amniotic fluid.

In conclusion, fetal thyroid function in perinatal management of pregnancy with T3-predominant Graves' disease can be tested using ultrasonography and MRI. Further research is needed to develop a standard of care for pregnant women and their fetuses when maternal Graves' disease with T3 toxicosis is present.

Abbreviations

AFI: Amniotic fluid index; CI: Confidence interval; FT3: Free triiodothyronine; FT4: Free thyroxine; IU/L: International Units/Liter; Mm: Thiamazole; MRI: Magnetic resonance imaging; NICU: Neonatal intensive care unit; pH: Potential hydrogen; PTU: Propylthiouracil; PUBS: Percutaneous umbilical blood sampling; T3: Triiodothyronine; T4: Thyroxine; T45'D: Thyroxine 5'deiodinase; TRAb: TSH receptor autoantibody; TSH: Thyroid stimulating hormone

Acknowledgments

We would like to acknowledge our clinical team for their role in the management of this challenging case.

Authors' contributions

AF, AS, CA, SK, YS and HM were the treating obstetricians. HA served as a pediatric consultant and YF as an endocrine consultant. AF carried out the retrospective review of the case, and participated in the design, writing, and organization of the manuscript. AS and YT conceived the study and its design. All authors read and approved the final manuscript.

Funding

No funding was used to support this study.

Availability of data and materials

The datasets used and/or analyzed during the current consent study are available from the corresponding author on reasonable request.

Ethics approval and consent to participate

Written informed consent was obtained from the mother for both herself and her child, and this study was approved by the ethical board of Akita University Graduate School of Medicine and Faculty of Medicine. (approval number:2392).

Consent for publication

Written informed consent was obtained from the mother for both herself and her child for the procedure, publication of this case report and accompanying images.

Competing interests

The authors declare that they have no competing interests.

Author details

¹Department of Obstetrics and Gynecology, Akita University Hospital, 1-1-1 Hondo, Akita 010-8543, Japan. ²Perinatal Medical Center, Japanese Red Cross

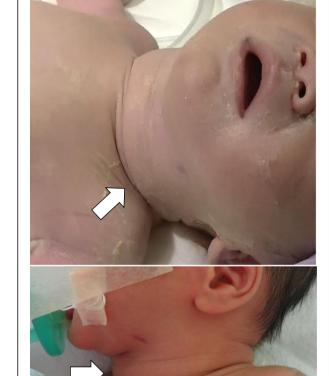

Akita Hospital, Akita, Japan. ³Department of Neonatal Medicine, Akita University Hospital, Akita, Japan. ⁴Department of Diabetes and Endocrinology, Akita University Hospital, Akita, Japan.

Received: 26 February 2020 Accepted: 25 May 2020 Published online: 03 June 2020

References

- Fisher DA, Dussault JH, Foley TP Jr, Klein AH, LaFranchi S, Larsen PR, et al. Screening for congenital hypothyroidism: results of screening one million north American infants. J Pediatr. 1979;94:700–5.
- Fisher DA, Klein AH. Thyroid development and disorders of thyroid function in the newborn. N Engl J Med. 1981;304:702–12.
- Japan Thyroid Association. Guidelines for the Diagnosis of Graves' Disease 2019. Tokyo: Nankodo; 2019. p. 161–3. (in Japanese).
- Alexander EK, Pearce EN, Brent GA, Brown RS, Chen H, Dosiou C, et al. Guidelines of the American Thyroid Association for the diagnosis and Management of Thyroid Disease during pregnancy and the postpartum. Thyroid. 2017;27:315–89.
- Takamatsu J, Sugawara M, Kuma K, Kobayashi A, Matsuzuka F, Mozai T, et al. Ratio of serum triiodothyronine to thyroxine and the prognosis of triiodothyronine-predominant Graves' disease. Ann Intern Med. 1984;100:372–5.
- Hashimoto H, Hashimoto K, Suehara N. Successful in utero treatment of fetal goitrous hypothyroidism: case report and review of the literature. Fetal Diagn Ther. 2006;21:360–5.
- Ribault V, Castanet M, Bertrand AM, Guibourdenche J, Vuillard E, Luton D, et al. Experience with intraamniotic thyroxine treatment in nonimmune fetal goitrous hypothyroidism in 12 cases. J Clin Endocrinol Metab. 2009;94:3731–9.
- Bernardes LS, Ruano R, Sapienza AD, Maganha CA, Zugaib M. Nomograms of fetal thyroid measurements estimated by 2-dimensional sonography. J Clin Ultrasound. 2008;36:193–9.
- Vade A, Gottschalk ME, Yetter EM, Subbaiah P. Sonographic measurements of the neonatal thyroid gland. J Ultrasound Med. 1997;16:395–9.
- Mehari A, Challa F, Gebreyesus G, Alemayehu D, Seifu D. Establishment of reference intervals of thyroid function tests from cord blood of neonates in two selected hospitals, Addis Ababa, Ethiopia. BMC Pediatr. 2016;16:118. https://doi.org/10.1186/s12887-016-0654-2.
- De Groot L, Abalovich M, Alexander EK, Amino N, Barbour L, Cobin RH, et al. Management of thyroid dysfunction during pregnancy and postpartum: an Endocrine Society clinical practice guideline. J Clin Endocrinol Metab. 2012; 97:2543–65.
- Volumenie JL, Polak M, Guibourdenche J, Oury JF, Vuillard E, Sibony O, et al. Management of fetal thyroid goitres: a report of 11 cases in a single perinatal unit. Prenat Diagn. 2000;20:799–806.
- Davis LE, Lucas MJ, Hankins GD, Roark ML, Cunningham FG. Thyrotoxicosis complicating pregnancy. Am J Obstet Gynecol. 1989;160:63–70.
- Abraham P, Avenell A, McGeoch SC, Clark LF, Bevan JS. Antithyroid drug regimen for treating Graves' hyperthyroidism. Cochrane Database Syst Rev. 2010. https://doi.org/10.1002/14651858.CD003420.pub4.
- Laurberg P, Bournaud C, Karmisholt J, Orgiazzi J. Management of Graves' hyperthyroidism in pregnancy: focus on both maternal and foetal thyroid function, and caution against surgical thyroidectomy in pregnancy. Eur J Endocrinol. 2009. https://doi.org/10.1530/EJE-08-0663.
- Berry SM, Stone J, Norton ME, Johnson D, Berghella V. Fetal blood sampling. Am J Obstet Gynecol. 2013;209:170–80.
- Huel C, Guibourdenche J, Vuillard E, Ouahba J, Piketty M, Oury JF, et al. Use of ultrasound to distinguish between fetal hyperthyroidism and hypothyroidism on discovery of a goiter. Ultrasound Obstet Gynecol. 2009; 33:412–20.
- Fujii S, Nagaishi J, Mukuda N, Kaneda S, Inoue C, Fukunaga T, et al. Evaluation of fetal thyroid with 3D gradient Echo T1-weighted MR imaging. Magn Reson Med Sci. 2017;16:203–8.

Publisher's Note

Springer Nature remains neutral with regard to jurisdictional claims in published maps and institutional affiliations.

Ready to submit your research? Choose BMC and benefit from:

- fast, convenient online submission
- thorough peer review by experienced researchers in your field
- rapid publication on acceptance
- support for research data, including large and complex data types
- gold Open Access which fosters wider collaboration and increased citations
- maximum visibility for your research: over 100M website views per year

At BMC, research is always in progress.

Learn more biomedcentral.com/submissions

