CASE REPORT

Open Access

Endometrial carcinoma in a gravid uterus: a case report and literature review



Mayu Shiomi, Shinya Matsuzaki^{*}, Eiji Kobayashi, Takeya Hara, Satoshi Nakagawa, Tsuyoshi Takiuchi, Kazuya Mimura, Yutaka Ueda, Takuji Tomimatsu and Tadashi Kimura

Abstract

Background: Endometrial carcinoma (EC) is rarely diagnosed during pregnancy. Therefore, the histopathological findings, clinical course, and gross appearance of the resected uterus during pregnancy are not well known. We present a case of EC diagnosed during pregnancy. In addition, we reviewed the literature dating from January 1995 to March 2019 for cases of EC diagnosed during pregnancy and within 15 months after pregnancy, and we discussed this topic to improve the understanding of this rare condition.

Case presentation: A 35-year-old woman underwent an urgent cesarean delivery in gestational week 35 due to antepartum bleeding caused by placenta previa. Hysterectomy was performed with the diagnosis of placenta accreta spectrum (PAS). Remarkably, the postoperative gross and histopathological examinations revealed an endometrioid adenocarcinoma (grade 1). The histopathological findings revealed a pattern similar to that of EC not related with pregnancy. Immunohistochemistry revealed an overexpression of the estrogen and progesterone receptors; however, the p53 expression was negative. We performed laparoscopic bilateral salpingo-oophorectomy and pelvic lymphadenectomy 102 days after the cesarean hysterectomy, and confirmed surgical stage IA without metastases. Our

patient has had no recurrence in 4 years after the cesarean delivery.

An electronic search of the literature revealed 25 cases of EC (including our case) diagnosed during or after pregnancy. Sixteen of the 25 patients were diagnosed after abortions in the first trimester, 9 were diagnosed within 14 months of childbirth, and our case was the first with diagnosis from a surgical specimen of peripartum hysterectomy due to the PAS. In 23 of the 25 cases endometrioid adenocarcinoma grade 1 to 2 was found, and it seemed to have a good prognosis.

Conclusion: The present findings suggest that careful examination of a resected uterus is essential, even when surgery is performed for an obstetric indication. Our case is an extremely rare case of EC during pregnancy; the histopathological pattern was similar to that of typical EC, and no recurrence was noted. The high levels of estrogen and progesterone during pregnancy did not seem to promote tumor progression in our case.

Keywords: Placenta accreta spectrum, Placenta previa, Pregnancy, Endometrioid carcinoma endometrial carcinoma, Endometrial cancer

This study presents a case of endometrioid carcinoma diagnosed during pregnancy. We performed literature review and discussed this topic. We have discussed the effects of pregnancy on endometrioid carcinoma in a previous study. Our present study found the points listed below.

- 1. Although endometrial carcinoma during pregnancy is extremely rare, careful observation of the resected uterus is needed to avoid a missed diagnosis.
- 2. In our case, histopathological and immunohistochemical findings were consistent with endometrioid adenocarcinoma grade 1. The patient has been disease-free for about 4 years after cesarean hysterectomy. The high levels of estrogen and progesterone during pregnancy did not seem to promote tumor progression in our case.

© The Author(s). 2019 **Open Access** This article is distributed under the terms of the Creative Commons Attribution 4.0 International License (http://creativecommons.org/licenses/by/4.0/), which permits unrestricted use, distribution, and reproduction in any medium, provided you give appropriate credit to the original author(s) and the source, provide a link to the Creative Commons license, and indicate if changes were made. The Creative Commons Public Domain Dedication waiver (http://creativecommons.org/publicdomain/zero/1.0/) applies to the data made available in this article, unless otherwise stated.



^{*} Correspondence: zacky@gyne.med.osaka-u.ac.jp

Department of Obstetrics and Gynecology, Osaka University Graduate School of Medicine, 2-2 Yamadaoka, Suita, Osaka 565-0871, Japan

3. Although high levels of estrogen (which has a promoting effect on endometrioid carcinoma) and progesterone (which has an anti-tumor effect on endometrioid carcinoma) were observed, most authors reported that the endometrioid carcinoma associated with pregnancy had a good prognosis with minimal myometrial invasion.

Background

Endometrial carcinoma (EC) is the fourth most common cancer in women in high-income countries; however, EC commonly occurs in peri- or postmenopausal women, and only 5% of women are diagnosed with adenocarcinoma before the age of 40 years [1, 2]. Therefore, the coexistence of EC and pregnancy is rare. Moreover, EC is rarely detected during pregnancy or within a year postpartum because the tumor can disrupt the pregnancy. Although a previous study had already reviewed the latest 35 reports on EC coexisting with pregnancy during the last 80 years [3], the outcome of EC associated with pregnancy and the effect of pregnancy on EC is not well known. Previous literature review also showed that there have been no reports of diagnosing EC during pregnancy in the surgical specimen of cesarean hysterectomy. Therefore, we report a case of EC diagnosed in a postoperative histopathological examination after total hysterectomy for placenta accreta spectrum (PAS), and we additionally present the results of a literature review on this matter.

Case presentation

A 35-year-old woman (gravida 2, para 1) was referred to our hospital due to placenta previa at gestational week 31. Her medical history was unremarkable, and her previous pregnancy was an uncomplicated, normal vaginal delivery at gestational week 38. Her current pregnancy was uncomplicated except for the placenta previa. She denied abnormal genital bleeding before the current pregnancy. Cervical cytology performed during early pregnancy was negative for intraepithelial lesions. Vaginal ultrasonography revealed total placenta previa and one lacuna (Fig. 1a). Magnetic resonance imaging (MRI) at gestational week 31 revealed total placenta previa and loss of the myometrium between the placenta and bladder wall (Fig. 1b). Other MRI findings of PAS such as uterine bulging, heterogenous placenta, and T2 dark band were not observed. Based on these findings, we suspected PAS, and an emergency cesarean delivery was performed owing to antepartum bleeding (approximately 100 mL) at gestational week 35. An abdominal midline incision was made, and a healthy male infant weighing 2274 g (-0.42 SD) was delivered with Apgar scores of 8 and 9, at 1 and 5 min, respectively. The placenta was not delivered within 30 min after fetal delivery, thus requiring hysterectomy for PAS. Estimated blood loss was 1000 mL. The postoperative course was uneventful, and the patient and baby were discharged on the 8th postoperative day.

Part of the chorion and placenta were adhered to the uterus (Fig. 2a). The resected uterus was divided to 7 specimens in order to perform macroscopic and histopathological analyses. The surgical specimen showed a white polyp measuring 2 cm, which parted from the uterine fundus and the lower uterine segment (Fig. 2b). Histopathological examination of the tumor involving the lower uterine segment revealed endometrioid adenocarcinoma (Grade 1), with < 50% myometrial invasion and positive expression of estrogen and progesterone receptors, in addition to PAS (Fig. 3a and b). Notably, the tumor involving the uterine fundus did not show

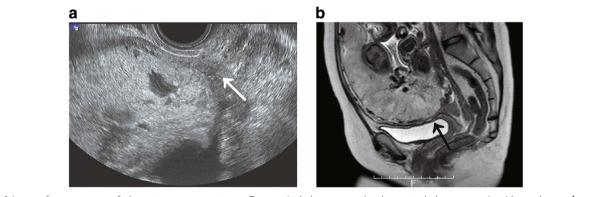

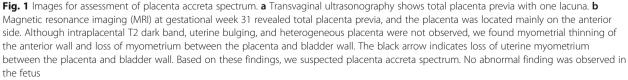

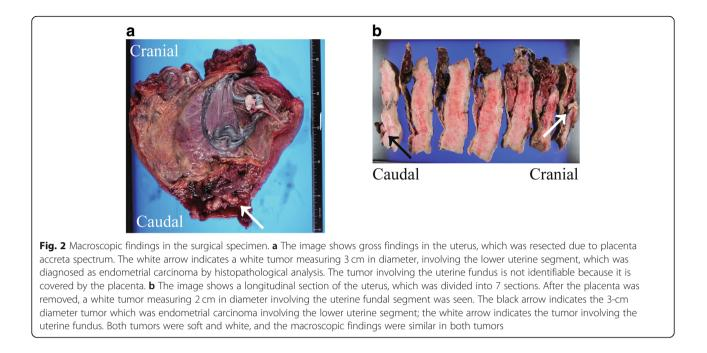

myometrial invasion. Histopathological findings were similar in both tumors located in the uterine lower segment and uterine fundus. A retrospective review of the MRI images obtained during pregnancy revealed the tumor involving the uterine fundus, although involvement of the lower uterine segment was difficult to detect (Fig. 3c). We performed a laparoscopic bilateral salpingooophorectomy and pelvic lymphadenectomy 102 days after cesarean hysterectomy and confirmed the absence of metastases. The tumor was a stage IA lesion based on the International Federation of Gynecology and Obstetrics system. Follow-up performed 4 years after cesarean hysterectomy revealed no recurrence.

Discussion and conclusion

Our case demonstrated the gross and histopathological findings, MRI findings, and clinical course of EC during pregnancy. To discuss this rare condition, we performed a literature review of cases of endometrioid carcinoma associated with pregnancy. We defined EC associated with pregnancy as diagnosed at delivery to within 15 months after pregnancy. We performed a search of PubMed, MEDLINE, and Scopus databases for the period between January 1995 and March 2019, using the following key words: "endometrial cancer", "endometrial carcinoma", "endometrioid cancer", "endometrioid carcinoma", "corpus cancer", "pregnancy", "abortion", and "postpartum" in various combinations. We excluded non-English articles, discontinued journal and those published before 1995. We summarized the timing of diagnosis, outcome of EC, symptoms, diagnosis of histopathological examination, surgical stage (base on FIGO 2008) [4], and surgical treatment for EC. We also listed the authors' opinions and discussions about the effect of pregnancy on the prognosis of EC.

A total of 18 studies with 25 cases of EC associated with pregnancy (including our case) have been reported [3, 5–20]; 9 cases were identified postpartum up to the 14-month; 16 cases were diagnosed at the time of D&C for first-trimester spontaneous or elective abortion. These results suggest that clinicians should consider EC after pregnancy even though abnormal bleeding is often observed after pregnancy, and EC associated with pregnancy is rare. Our literature review revealed that there were no previous reports of a diagnosis of EC based on an examination of the resected uterus following cesarean hysterectomy for PAS [3, 7]. Although our case is extremely rare, clinicians should check the macroscopic finding of the resected uterus carefully regardless of the indication for hysterectomy.

Our literature review showed that the histopathological classification was endometrioid adenocarcinoma grade 1–2 in 23 of the 25 cases, unknown grade of endometrioid adenocarcinoma in 1 of the 25 cases, and poorly differentiated adenosquamous carcinoma in 1 of the 25 cases. Immunohistochemical (IHC) analysis was performed in 9 of the 24 cases and revealed a typical staining pattern as previously reported [21, 22]. Previous reports have shown that women younger than 45 years rarely developed EC, and the most common subtype of classification in younger women was endometrioid adenocarcinoma grade 1–2 [23, 24]. Although the number was limited, these results suggested that pregnancy did not affect the subtype and IHC staining pattern of

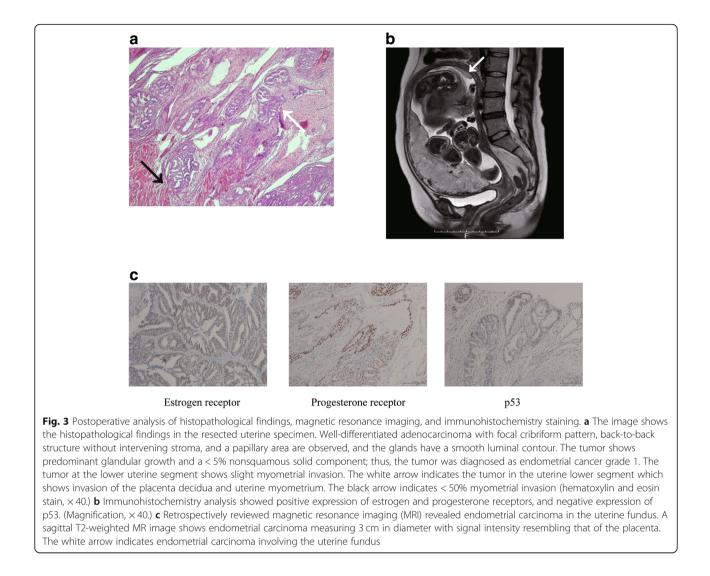

EC. We considered that our literature review might be biased because we could include only published literature and cases that made it to the scientific publication stage and this condition might be under-reported; thus, this is the limitation of our study.

The case we presented is rare, and this report highlights several interesting points, as follows: 1. It describes the histopathological analysis of EC during pregnancy; 2. It describes a tumor involving the lower uterine segment and simultaneously the uterine fundus; and 3. It describes the MRI appearance of EC during pregnancy.

Histopathological examination of the specimen revealed EC that presented as a well-differentiated adenocarcinoma with a focal cribriform pattern, back-to-back structure, and a papillary area. Although IHC analysis showed positive expression of estrogen and progesterone receptors, our patient did not demonstrate any metastases, and no recurrence was observed 4 years after the cesarean hysterectomy. These features resemble those of typical grade 1 endometrioid adenocarcinoma [25–27]. We concluded that the high-dose estrogen and progesterone condition during pregnancy did not promote progression of the EC. As shown in Table 1, most authors considered that pregnancy did not worsen the prognosis of EC. Further cases are expected to discuss how the pregnancy affects the prognosis of EC. Moreover, the histopathological and IHC findings in our case showed similar pattern to those of typical EC.

The reason for the presentation of separate tumors at the uterine fundus and lower uterine segment is unknown. Histopathological analysis of both tumors showed similar findings; thus, we concluded that the tumor presented as 2 separate growths at the aforementioned sites owing to enlargement of the uterus during pregnancy (although this remains speculative). Other possibilities considered were metastasis or multi-site involvement of EC. Myometrial invasion was insignificant; thus, we excluded metastasis as a possible etiology. The

pregnanc
with
a associated
carcinoma a
ndometrioid
s for ei
inding
review fi
literature r
of the
A summary
Table 1

First author	Year (Reference	Age (vears)	Timing of diagnosis	ignosis	Outocome	Period after	Symptoms	The results of histopathogical	Immunohisotocheical staining	Stage	Surgical treatment
	number)					diagnosis		examination	2000		
Kovács AG	1996 [5]	35	Abortion	AA	NED	1 year	Abnormal genital bleeding	EA grade 1–2	NA	Ā	Brachytherapy + TAH + BSO + RT
The authors hy	pothesized th	hat pregr	The authors hypothesized that pregnancy may adversely affect th	ersely affect the	tumor grow	th; howevei	', it cannot be prove	e tumor growth; however, it cannot be proven because of the limited number of cases.	ted number of cases.		
Kodama J	1997 [6]	30	Postpartum	7 months	DOD	8 months	Abnormal genital bleeding	Poorly differentiated adenosquamous carcinoma	A N	J	U
The authors op	vined that an	immatur	e, progesteron	The authors opined that an immature, progesterone-unresponsive		n could be	the possible mechar	nism of allowing endc	endometrium could be the possible mechanism of allowing endometrial carcinoma to develop in pregnancy.	elop in	pregnancy.
Schammel DP	1998 [7]	38	Abortion	9 weeks	NED	58 months	Infertility	EA grade 1	NA	₹	Repeat curettage with progesterone therapy
		41	Abortion	13 weeks	NED	48 months	Abnormal genital bleeding	EA grade 1	NA	Ā	TAH + BSO
		29	Abortion	9–10 weeks	NA	NA	None	EA grade 1	NA	۲	NA
		34	Abortion	13 weeks	NED	12 months	Abnormal genital bleeding	EA grade 1	NA	۲	TAH + BSO
		33	Postpartum	During cesarean delivery	NED	57 months	None	EA grade 1	ΥN	A	Repeat curettage with progesterone therapy
The authors considered that the fate of the more advanced-stage progesterone.	insidered tha	t the fate	of the more a		tumors with .	deeper myc	metrial invasion or l	high-grade cytologic 1	features may be less subje	ect to th	tumors with deeper myometrial invasion or high-grade cytologic features may be less subject to the protective effects of gestational
Ayhan A	1999 [8]	44	Abortion	5 weeks	AN	NA	Abnormal genital bleeding	EA grade 1	NA	≤	TAH + BSO + LND + OM
The authors cit	ed a previou	's report v	The authors cited a previous report which observed that hCG inh	d that hCG inhik	oits the DMB/	A-induced b	rreast carcinogenesis	in rats through an in	ibits the DMBA-induced breast carcinogenesis in rats through an insulin-like growth factor-dependent mechanism.	epender	nt mechanism.
Foersterling DL	1999 [9]	31	Postpartum	9 weeks	NED	1 year	Abnormal genital bleeding	EA grade 1	NA	Ā	TAH + BSO
The authors op which become	s neoplastic i	pregnanc may be se	-y-associated el ensitive to estr	The authors opined that in pregnancy-associated endometrial carcinoma, part of the lining which becomes neoplastic may be sensitive to estrogen, yet unresponsive to progesterone.	inoma, part c ponsive to pr	of the lining rogesterone	undergoes gestatio.	nal change, whereas ;	another part becomes ne	oplastic.	The authors opined that in pregnancy-associated endometrial carcinoma, part of the lining undergoes gestational change, whereas another part becomes neoplastic. The portion of the endometrium which becomes neoplastic may be sensitive to estrogen, yet unresponsive to progesterone.
Vaccarello L 1999 [10]	1999 [10]	35	Abortion	9 weeks	NED	31 months	Abnormal genital bleeding	EA grade 1	NA	₹	TAH + BSO
		40	Postpartum	4 months	NED	6 years	Abnormal genital bleeding	EA grade 1	NA	R	TAH + BSO
		32	Postpartum	4 months	NED	3.5 years	Abnormal genital bleeding	EA grade 2	NA	AN	TAH + BSO
They conclude	d that with c	oncomita	ant secretory er	ndometrium, th	e malignant r	regions mus	They concluded that with concomitant secretory endometrium, the malignant regions must be progesterone refractory.	efractory.			
Mitsushita J	2000 [11]	28	Postpartum	6 months	Ч	AN	Previous history of endometrioid carcinoma	EA grade 1	ER: positive PR: positive	≤	ТАН

The authors did not discuss the association between pregnancy and endometrioid carcinoma.

First author	Year (Reference number)	Age (years)	Timing of diagnosis	gnosis	Outocome	e Period after diagnosis	Symptoms	The results of histopathogical examination	Immunohisotocheical staining	Stage	Stage Surgical treatment
Kovács AG	1996 [5]	35	Abortion	NA	NED	1 year	Abnormal genital bleeding	EA grade 1–2	NA	Ч	Brachytherapy + TAH + BSO + RT
Ishioka S	2000 [12]	25	Postpartum	14 months	NED	6 months	Abnormal genital bleeding	EA grade 1	ER: positive PR: negative p53: negative	₹	mRH + BSO + LND
The authors co	ncluded that	: the occ	The authors concluded that the occurrence of postpartum EC		s extremely ra	are probably	due to the anti-tum	was extremely rare probably due to the anti-tumor effects of progesterone.	erone.		
Ichikawa Y	2001 [13]	35	Postpartum	6 months	NED	3.5 years	Lower abdominal pain	EA grade 1	NA	B	TAH + BSO + LND + OM + Appendectomy
The authors sp	veculated that	t high pr	The authors speculated that high progesterone levels during pregnancy may protect against EC.	els during pregi	nancy may p	vrotect again	st EC.				
Itoh K	2004 [14]	39	Postpartum	6 months	NED	3 years	Abnormal genital bleeding	EA grade 1	ER: negative PR: negative	B	TAH + BSO + LND
The authors co	uncluded that	the anti	icancer effect of	^c progesterone	during pregr	nancy was ir	The authors concluded that the anticancer effect of progesterone during pregnancy was in effect in these tumors.	iors.			
Hannuna KY 2009 [3]	2009 [3]	34	Abortion	12 weeks	NED	18 months	Abortion	EA grade 1–2	ER: positive PR: positive CK7: positive CK20: negative B-hCG: negative E-cadherin: positive Placental alkaline phosphatase: positive	Ā	D&C
The authors speculated spontation.	bortion.	t the pre	sence of EC mi <u>c</u>	ght have been	related to a {	hypoxic dan	nage of the chorioni	c villi. It might sugges	st a causal correlation bet	ween e	The authors speculated that the presence of EC might have been related to a hypoxic damage of the chorionic villi. It might suggest a causal correlation between endometrial malignancy and spontaneous abortion.
The authors fo	und that mos	st case re	The authors found that most case reports of first trimester EA		also reported	l as arising ir	are also reported as arising in a focal lesion.				
Terada T	2009 [15]	29	Concurrent endometrial adenocarcinoma and an early pregnancy loss	ndometrial ma and an icy loss icy loss	Ч Ч	Υ Ζ	Abortion	EA grade 2	ER: positive PR: positive p53: positive vimentin: positive CA19-9: focal positive CA125: positive Ki-67: 80% labelling CEA: negative PTEN: negative p16: negative	Ч Z	Repeat curettage without progesterone therapy
The authors co	unsidered that	t EC asso	sciated with pre-	gnancy were n	nostly in stag	tes IA, and v	The authors considered that EC associated with pregnancy were mostly in stages IA, and were histologically EAs.	As.			
Akil A	2012 [16]	45	Concurrent endometrial adenocarcinoma and an early pregnancy loss	ndometrial ma and an cy loss	NA	NA	Abortion	EA grade 1	NА	₹	TAH + BSO + LND

TAH + BSO + LND

≤

Ki67: positive

Abnormal genital EA grade 1 bleeding

ΑA

ΑN

8 weeks

Abortion

36

Saciragic L 2014 [17]

The authors concluded that the routine histological examination of the curettage specimens for all first trimester abortions, independent of the age of the patient, should be encouraged.

First author	Year (Reference number)	Age (years)	Timing of diagnosis	gnosis	Outocome	e Period after diagnosis	Symptoms	The results of histopathogical examination	Immunohisotocheical Stage Surgical treatment staining	Stage	Surgical treatment
Kovács AG 1996 [5]	1996 [<mark>5</mark>]	35	Abortion	NA	NED	1 year	Abnormal genital bleeding	EA grade 1–2	NA	Ч	Brachytherapy + TAH + BSO + RT
The authors di pregnancy and	iscussed that i d subsequentl	in a won y allowe	The authors discussed that in a woman with progesterone-resistant endometrium, development of en pregnancy and subsequently allowed to proliferate further due to a lack of response to progesterone.	sterone-resistal further due to	nt endometri a lack of res	um, develor ponse to pr	oment of endometria ogesterone.	l carcinoma could t	oe potentiated by the relati	ively hy	The authors discussed that in a woman with progesterone-resistant endometrium, development of endometrial carcinoma could be potentiated by the relatively hyperestrogenic environment of early pregnancy and subsequently allowed to proliferate further due to a lack of response to progesterone.
Bayoglu Tekin Y	2014 [18]	36	Abortion or ectopic pregnancy	AN	NED	1 year	Ectopic pregnancy EA grade 1	EA grade 1	ЧA	AN	Curettage with progesterone therapy
The authors th	nough that the	e presen	ce of EC might	have been relà	ated to the d	amage of th	se chorionic villi, suge	gesting a causal con	The authors though that the presence of EC might have been related to the damage of the chorionic villi, suggesting a causal correlation between EC and spontaneous abortions.	pontan€	eous abortions.
Zhou F	2015 [19]	40	Concurrent endometrial adenocarcinoma and an early pregnancy loss	ndometrial ma and an cy loss	AN	AN	Abortion	EA grade 1	ER: positive PR: positive p53: negative	AN	Repeat curettage without progesterone therapy
		33	Concurrent endometrial adenocarcinoma and an early pregnancy loss	ndometrial ma and an cy loss	AN	AN	Abortion	EA grade 1	ER: positive PR: positive p53: negative	AA	Repeat curettage without progesterone therapy
The authors co	onsidered tha	t the care	eful histological	examination c	of the curetta	ige specime.	ns for all first trimest	er pregnancy losses	The authors considered that the careful histological examination of the curettage specimens for all first trimester pregnancy losses should be encouraged.		
Rizzuto I	2019 [20]	29	Pregnancy of NA 7 weeks gestation	AN	NED	8 years	Abnormal genital bleeding	EA	ΥZ	AN	Serial endometrial biopsy with insertion of a Levonorgestrel intrauterine device
Conservative n	nanagement i	for EC in	Conservative management for EC in young women is possible		cluding a case	e with an in	including a case with an incidental diagnosis in pregnancy.	pregnancy.			
Our case	2019	35	Placenta accreta	Cesarean hysterectomy	VED	4 years	None	EA grade 1	ER: positive PR: positive	Ч	Cesarean hysterectomy Laparoscopic BSO + LND

List of abbreviations: BSO Bilateral salpingo-oophorectomy, C Chemotherapy, CK7 Cytokeratin 7, CK20 Cytokeratin 20, CA19–9 Cancer antigen 19–9, CA125 Cancer antigen 125, CEA Carcinoembryonic antigen, D&C Dilatation and curettage, DOD Dead of disease, EA EA, EC endometrioid carcinoma, EpC4M Epithelial cell adhesion molecule, ER Estrogen receptor, B-hCG Human chorionic gonadotropin β-subunit, LND Lymph node diseascion, mRH Modified radical hysterectomy, MA Not available, NED No evidence of disease, OM Omentectomy, PR Progesterone receptor, R7 Radiation therapy, TAH Transabdominal hysterectomy p53: negative spectrum

Shiomi et al. BMC Pregnancy and Childbirth (2019) 19:425 possibility of multi-site involvement of EC is difficult to exclude; however, the estimated frequency of this condition is low. Therefore, we concluded that the tumor separation could be attributed to the uterine enlargement during pregnancy.

MRI scans were retrospectively analyzed after the cesarean hysterectomy. We observed a lesion in the uterine fundus measuring approximately 3 cm in diameter with signal intensity similar to that of the placenta. Notably, this lesion was separate from the placenta. Clinicians must consider the possibility of EC in women with MRI scans showing such lesions during pregnancy.

In conclusion, our findings in this case suggest that careful analysis of MRI findings during pregnancy and gross examination of the resected uterus (in patients undergoing hysterectomy for obstetric complications) are essential, although EC during pregnancy is extremely rare. The literature review suggested that EC associated with pregnancy seemed to have a good prognosis.

Abbreviations

D&C: Dilatation & Curettage; EC: Endometrial carcinoma; IHC: Immunohistochemical; MRI: Magnetic resonance imaging; PAS: Placenta accreta spectrum

Acknowledgements

The authors thank H. Abe and K. Sakiyama for administrative assistance in the preparation of this manuscript.

Authors' contributions

MS, SM, EK, and YU made substantial contributions to conception and design, collected the clinical data and drafted as well as revised the manuscript. EK, TH, SN, TTa, TTo, and KM helped in reviewing the previous studies and drafting the manuscript. TK conceived and generally supervised of this study, and gave final approval of the version to be published. All authors read and approved the final manuscript.

Funding

There is no source of financial support or funding.

Availability of data and materials

Not applicable.

Ethics approval and consent to participate

This study was approved by the Institutional Review Board and the Ethics Committee of the Osaka University Hospital (approval #15240, approved on September 10, 2015).

Consent for publication

Written informed consent was obtained from the patient for publication of this case report and any accompanying images. A copy of the written consent is available for review by the Editor of this journal.

Competing interests

Shinya Matsuzaki is an Associate Editor for BMC Pregnancy and Childbirth. The authors declare no conflicts of interest about this study. All of authors have no competing financial interests regarding this study.

Received: 3 June 2019 Accepted: 4 September 2019 Published online: 20 November 2019

References

 Soliman PT, Oh JC, Schmeler KM, Sun CC, Slomovitz BM, Gershenson DM, et al. Risk factors for young premenopausal women with endometrial cancer. Obstet Gynecol. 2005;105:575–80.

- Jordan SJ, Na R, Johnatty SE, Wise LA, Adami HO, Brinton LA, et al. Breastfeeding and endometrial Cancer risk: an analysis from the epidemiology of endometrial Cancer consortium. Obstet Gynecol. 2017;129: 1059–67.
- Hannuna KY, Putignani L, Silvestri E, Pisa R, Angioli R, Signore F. Incidental endometrial adenocarcinoma in early pregnancy: a case report and review of the literature. Int J Gynecol Cancer. 2009;19:1580–4.
- Pecorelli S. Revised FIGO staging for carcinoma of the vulva, cervix, and endometrium. Int J Gynaecol Obstet. 2009;105:103–4.
- Kovacs AG, Cserni G. Endometrial adenocarcinoma in early pregnancy. Gynecol Obstet Investig. 1996;41:70–2.
- Kodama J, Yoshinouchi M, Miyagi Y, Kobashi Y, Kamimura S, Okuda H, et al. Advanced endometrial cancer detected at 7 months after childbirth. Gynecol Oncol. 1997;64:501–6.
- Schammel DP, Mittal KR, Kaplan K, Deligdisch L, Tavassoli FA. Endometrial adenocarcinoma associated with intrauterine pregnancy. A report of five cases and a review of the literature. Int J Gynecol Pathol. 1998;17:327–35.
- Ayhan A, Gunalp S, Karaer C, Gokoz A, Oz U. Endometrial adenocarcinoma in pregnancy. Gynecol Oncol. 1999;75:298–9.
- Foersterling DL, Blythe JG. Ovarian carcinoma, endometrial carcinoma, and pregnancy. Gynecol Oncol. 1999;72:425–6.
- Vaccarello L, Apte SM, Copeland LJ, Boutselis JG, Rubin SC. Endometrial carcinoma associated with pregnancy: a report of three cases and review of the literature. Gynecol Oncol. 1999;74:118–22.
- Mitsushita J, Toki T, Kato K, Fujii S, Konishi I. Endometrial carcinoma remaining after term pregnancy following conservative treatment with medroxyprogesterone acetate. Gynecol Oncol. 2000;79:129–32.
- Ishioka S, Sagae S, Saito T, Sugimura M, Akutagawa N, Nishimura M, et al. A case of uterine endometrial carcinoma 15 months post-partum. J Obstet Gynaecol Res. 2000;26:417–20.
- Ichikawa Y, Takano K, Higa S, Tanabe M, Wada A, Sugita M, et al. Endometrial carcinoma coexisting with pregnancy, presumed to derive from adenomyosis: a case report. Int J Gynecol Cancer. 2001;11:488–90.
- Itoh K, Shiozawa T, Shiohara S, Ashida T, Konishi I. Endometrial carcinoma in septate uterus detected 6 months after full-term delivery: case report and review of the literature. Gynecol Oncol. 2004;93:242–7.
- Terada T. Endometrial adenocarcinoma in spontaneous abortion. Pathology. 2009;41:694–5.
- Akil A, Kaya B, Karabay A, Kibar Y. Concurrent endometrial adenocarcinoma and an early pregnancy loss. Arch Gynecol Obstet. 2012;286:1089–90.
- Saciragic L, Ball CG, Islam S, Fung-Kee-Fung M. Incidental endometrial carcinoma diagnosed at first trimester pregnancy loss: a case report. J Obstet Gynaecol Can. 2014;36:1010–3.
- Bayoglu Tekin Y, Guvendag Guven ES, Sehitoglu I, Guven S. Tubal pregnancy associated with endometrial carcinoma after in vitro fertilization attempts. Case Rep Obstet Gynecol. 2014;2014:481380.
- Zhou F, Qian Z, Li Y, Qin J, Huang L. Endometrial adenocarcinoma in spontaneous abortion: two cases and review of the literature. Int J Clin Exp Med. 2015;8:8230–3.
- Rizzuto I, Nicholson R, Dickinson K, Juang HJ, MacNab W, Rufford B. A case of incidental endometrial adenocarcinoma diagnosed in early pregnancy and managed conservatively. Gynecol Oncol Rep. 2019;28:101–3.
- Cancer Genome Atlas Research N, Kandoth C, Schultz N, Cherniack AD, Akbani R, Liu Y, et al. Integrated genomic characterization of endometrial carcinoma. Nature. 2013;497(7447):67–73.
- 22. Murali R, Soslow RA, Weigelt B. Classification of endometrial carcinoma: more than two types. Lancet Oncol. 2014;15:e268–78.
- Reed SD, Newton KM, Clinton WL, Epplein M, Garcia R, Allison K, et al. Incidence of endometrial hyperplasia. Am J Obstet Gynecol. 2009;200: 678 e1–6.
- 24. Committee on Practice B-G. Practice bulletin no. 128: diagnosis of abnormal uterine bleeding in reproductive-aged women. Obstet Gynecol. 2012;120: 197–206.
- Matsuo K, Machida H, Shoupe D, Melamed A, Muderspach LI, Roman LD, et al. Ovarian conservation and overall survival in young women with earlystage low-grade endometrial Cancer. Obstet Gynecol. 2016;128:761–70.
- 26. Sorosky Jl. Endometrial cancer. Obstet Gynecol. 2008;111(2 Pt 1):436-47.
- Guan J, Xie L, Luo X, Yang B, Zhang H, Zhu Q, et al. The prognostic significance of estrogen and progesterone receptors in grade I and II endometrioid endometrial adenocarcinoma: hormone receptors in risk stratification. J Gynecol Oncol. 2019;30:e13.

Publisher's Note

Springer Nature remains neutral with regard to jurisdictional claims in published maps and institutional affiliations.

Ready to submit your research? Choose BMC and benefit from:

- fast, convenient online submission
- thorough peer review by experienced researchers in your field
- rapid publication on acceptance
- support for research data, including large and complex data types
- gold Open Access which fosters wider collaboration and increased citations
- maximum visibility for your research: over 100M website views per year

At BMC, research is always in progress.

Learn more biomedcentral.com/submissions

